Acta Balneologica

CZASOPISMO POLSKIEGO TOWARZYSTWA BALNEOLOGII I MEDYCYNY FIZYKALNEJ JOURNAL OF THE POLISH BALNEOLOGY AND PHYSICAL MEDICINE ASSOCIATION

TOM LXIV

NUMER 4 (170)/2022 NUMBER 4 (170)/2022 DWUMIESIĘCZNIK BIMONTHLY LIPIEC-SIERPIEŃ JULY-AUGUST



Acta Balneologica

REDAKCJA/EDITORIAL BOARD:

prof. Włodzisław Kuliński
– redaktor naczelny/Editor in Chief

REDAKCJA ZAGRANICZNA/ /FOREIGN EDITOR:

Walter Karpinski

REDAKTORZY TEMATYCZNI/ /TOPIC EDITORS:

dr Hanna Tomczak — rehabilitacja, balneologia, medycyna fizykalna dr Jacek Chojnowski — interna, balneologia, medycyna fizykalna dr Przemysław Adamczyk — urologia, balneologia, medycyna fizykalna dr Alicja Szymańska-Paszczuk balneokosmetologia

REDAKTORZY JĘZYKOWI/ /LANGUAGE EDITORS:

mgr Agnieszka Rosa prof. Oleksandr Pułyk

REDAKTOR STATYSTYCZNY/ /STATISTICAL EDITOR:

mgr Ewa Guterman

RADA NAUKOWA/ /SCIENTIFIC BOARD:

Przewodnicząca/Chairwoman:

prof. Irena Ponikowska, Ciechocinek

Członkowie/Members:

prof. Krzysztof Błażejczyk, Warszawa prof. Mirosław Boruszczak, Gdańsk dr hab. Marek Chabior, Szczecin

prof. Grzegorz Cieślar, Bytom prof. Wojciech Cieżkowski, Wrocław dr hab. Dariusz Dobrzyński, Warszawa prof. Andrzej M. Fal, Warszawa prof. Tomasz Ferenc, Łódź prof. Wojciech Gruszczyński, Łódź dr Piotr Kalmus, Bydgoszcz dr Woiciech Kasprzak, Poznań prof. Jerzy Kiwerski, Warszawa prof. Robert Latosiewicz, Białystok dr Teresa Latour, Poznań prof. Roman Ossowski, Bydgoszcz prof. Aleksander Ronikier, Warszawa prof. Włodzimierz Samborski, Poznań prof. Aleksander Sieroń, Bytom prof. Anna Straburzyńska-Lupa, Poznań dr Irena Walecka, Warszawa prof. Bohdan Wasilewski, Warszawa prof. Piotr Wiland, Wrocław prof. Jerzy Woy-Wojciechowski, Warszawa prof. Zygmunt Zdrojewicz, Wrocław

MIĘDZYNARODOWA RADA NAUKOWA/ /INTERNATIONAL SCIENTIFIC BOARD:

prof. Yuko Agishi, Japan
prof. Tomas Bender, Hungary
prof. Sholpan Bulekbayeva, Kazakhstan
prof. Pedro Cantista, Portugal
prof. Nino Chikhladze, Georgia
prof. Alina V. Chervinskaya, Russia
prof. David Ferson, USA
prof. Antonelle Fioravanti, Italy
prof. Christopher Gutenbrunner, Germany
prof. Giovanni Gurnari, Italy
prof. Shigeko Inokuma, Japan
prof. Zeki Karagulle, Turkey
dr Jan Lidaj, Slovak Republik

prof. Olga G. Morozowa, Ukraine dr K'tso Nghargbu, Nigeria prof. Yoshinori Ohtsuko, Japan prof. Vitalii Pashkov, Ukraine prof. Oleksandr Pulyk, Ukraine prof. Alexander N. Razumov, Russia prof. Christian François Roques, France prof. Krzysztof Schoeneich, Nigeria prof. Gabriel Reyes Secades, Cuba dr hab. Urszula Smorag, Germany prof. Umberto Solimene, Italy prof. Olga Surdu, Romania prof. Sergo I. Tabagari, Georgia prof. Rosalba Vanni, Italy dr Khaj Vu, USA prof. Olha Yezhova, Ukraine

WYDAWCA/PUBLISHER:

Wydawnictwo Aluna ul. Przesmyckiego 29 05-510 Konstancin Jeziorna www.actabalneologica.pl

KOORDYNATOR PROJEKTU/ /PROJECT COORDINATOR:

MEDDOM PRESS tel. 604-208-453 barbadom@wp.pl

OPRACOWANIE GRAFICZNE/ /GRAPHIC DESIGN:

Piotr Dobrzyński www.poligrafia.nets.pl

PRENUMERATA/SUBSCRIPTION:

prenumerata@wydawnictwo-aluna.pl

© Copyright by Aluna

Wydanie czasopisma Acta Balneologica w formie papierowej jest wersją pierwotną (referencyjną). Redakcja wdraża procedurę zabezpieczającą oryginalność publikacji naukowych oraz przestrzega zasad recenzowania prac zgodnie z wytycznymi Ministerstwa Edukacji i Nauki.

SPIS TREŚCI/CONTENTS

ORIGINAL ARTICLES/PRACE ORYGINALNF

| ı | AL ANTICLES/FRACE UNIQUINALINE | |
|---|---|-----|
| | Włodzisław Kuliński, Karolina Towarek Physical Therapy in Women After Mastectomy | 202 |
| | Fizykoterapia u kobiet po mastektomii | 283 |
| | Tetiana G. Bakaliuk, Nadiya R. Makarchuk, Halina O. Stelmakh Assessment of the Quality of Life of Patients with Diabetic Polyneuropathy Using Hydrogen Sulphide Baths Ocena jakości życia pacjentów z polineuropatią cukrzycową korzystających z kąpieli siarkowodorowych | 291 |
| | Iryna Babova, Iryna Balashova, Iryna Zabolotna | |
| | The Effectiveness of High-intensity Pulsed Magnetic Therapy in Rehabilitation | |
| | of Servicemen with Post-traumatic Osteoarthritis of Knee Joints | |
| | Skuteczność magnetoterapii pulsacyjnej o wysokiej intensywności w rehabilitacji żołnierzy | |
| | z pourazową chorobą zwyrodnieniową stawów kolanowych | 296 |
| | Yelyzaveta S. Sirchak, Yaroslav F. Filak, Vasilij Ye. Barani, Oleksandr I. Hetsko, Yaroslav O. Mykhalko, Nelli V. Bedey, Inna S. Borisova, Andriy V. Ilko | |
| | Application of "Polyana Kvasova" Mineral Water in the Complex Therapy | |
| | of Patients with Gastro-esophageal Reflux Disease and Osteochondrosis of the Spine | |
| | Zastosowanie wody mineralnej "Polyana Kvasova" w kompleksowej terapii pacjentów | 301 |
| | z chorobą refluksową przełyku i osteochondrozą kręgosłupa | 301 |
| | Yelyzaveta S. Sirchak, Mariana M. Lukach, Stepan S. Kydybyts, Mykhailo Yu. Kochar, Maria M. Nastich, Yevheniia E. Dankanych | |
| | Clinical Course of Liver Cirrhosis in Torch-infected Patients and the Possibility of Correction Using "Polyana Kvasova" Mineral Water | |
| | Przebieg kliniczny marskości wątroby u pacjentów z wywiadem infekcji z grupy TORCH | |
| | i możliwość zastosowania wody mineralnej "Polyana Kvasova" | 306 |
| | | 300 |
| | Dariusz Lachman, Piotr Winciunas, Jacek Lorkowski, Piotr Kupidurski, Zuzanna Komosińska Analysis of Decisions on Incapacity for Work Issued at the Polish Social Insurance Institution (ZUS) | |
| | in Relation to Persons with Multiple Sclerosis Before and After the Introduction | |
| | of Current Drug Treatment Programmes for Multiple Sclerosis in Poland | |
| | Analiza orzeczeń o niezdolności do pracy wydawanych w Zakładzie Ubezpieczeń Społecznych | |
| | w stosunku do osób ze stwardnieniem rozsianym przed i po wprowadzeniu aktualnie obowiązujących | |
| | programów lekowych leczenia stwardnienia rozsianego w Polsce | 311 |
| | Mykhaylo B. Shkolnyk, Vasyl M. Mykhalchuk, Yevgeniya B. Sharhorodska, Lidia M. Melenchuk | |
| | Evaluation of the Effectiveness of Methods of Rehabilitation Assistance to Children with Disabilities | |
| | in the Case of Musculoskeletal Disorders According to the Data of Parents' Questionnaire | |
| | Skuteczność metod pomocy rehabilitacyjnej u dzieci z niepełnosprawnościami związanymi | |
| | ze schorzeniami układu mięśniowo-szkieletowego oceniana na podstawie danych | |
| | z kwestionariuszy wypełnianych przez rodziców | 318 |
| | Liliya S. Babinets, Halyna O. Khomyn, Iryna M. Halabitska | |
| | The Complex Rehabilitation Effectiveness of Patients with Chronic Pancreatitis and Chronic Viral Hepatitis C | |
| | Skuteczność kompleksowej rehabilitacji u pacjentów z przewlekłym zapaleniem trzustki | |
| | oraz przewlekłym wirusowym zapaleniem wątroby typu C | 324 |
| | Anatolii I. Denysenko, Volodymyr I. Cherniy | |
| | Specific Features of Postoperative Rehabilitation of Patients with Secondary Hyperparathyroidism | |
| | After Parathyroid Surgery Intervention | |
| | Specyficzne cechy rehabilitacji u pacjentów poddawanych operacji przytarczyc z powodu ich wtórnej nadczynności | 327 |
| | Mariya A. Derbak, Oksana T. Hanych, Taras M. Ganich, Volodymyr V. Timashev, Vasilina V. Svistak, Valentyna Yu. Koval, Pavlo P. Ganynets | |
| | The Effectiveness of the Gastro-esophageal Reflux Disease Treatment | |
| | in Persons who have Completed Successful Chronic Hepatitis C Antiviral Therapy at the Rehabilitation Stage | |
| | Skuteczność leczenia choroby refluksowej przełyku u pacjentów, którzy ukończyli z sukcesem leczenie antywirusowe przewlekłego zapalenia wątroby na etapie rehabilitacji | 222 |
| | | 333 |
| | Vasyl I. Popovych, Oleksii I. Leta, Ivanna V. Koshel The Rehabilitation of the Nacorbayum and Migrahiama in Patients with Chronic Nacorbayum sitis | |
| | The Rehabilitation of the Nasopharyngeal Microbiome in Patients with Chronic Nasopharyngitis | 337 |
| | Rehabilitacja mikrobiomu nosogardzieli u pacjentów z przewlekłym zapaleniem nosogardzieli | 22/ |

| | Olga O. Hutsalenko, Ivan P. Katerenchuk, Ulia A. Kostrikova, Iryna V. Tsyganenko, Tetyana I. Yarmola, Lidiya A. Tkachenko, Lyudmila K. Ov | charenko |
|--------|--|----------|
| | Acupressure as a Method of Rehabilitation and Treatment of Patients with Gastroduodenal Pathology Akupresura jako metoda rehabilitacji i leczenia pacjentów ze schorzeniami żołądka i dwunastnicy | 342 |
| | Yuriy Rybert, Anatoliy Potapchuk, Lidiia Minko, Nataliya Magera, Yaryna Semchyshyn, Maksym Dubas, Vasyl Almashi Complex Rehabilitation of Orthodontic Pathology Combined with Temporomandibular Joint Disorders Kompleksowa rehabilitacja schorzeń ortodontycznych u osób z zaburzeniami skroniowo-żuchwowymi | 348 |
| | Tatiana V. Mostepan, Victoria V. Horachuk Rehabilitation Care: Opportunities for Integration Into Clinical Practice Opieka rehabilitacyjna: możliwości integracji z praktyką kliniczną | 353 |
| | Valentyn V. Bondarenko, Ivan M. Okhrimenko, Nataliia O. Bilevych, Mariia M. Rohovenko, Oleksii P. Tsurkan, Volodymyr A. Holyk Tendency of Dynamics of Physical and Mental Working Capacity of Law Enforcement Officers at Different Stages of their Professional Activities Kierunki zmian fizycznej i psychicznej zdolności do pracy funkcjonariuszy organów ścigania na różnych etapach ich aktywności zawodowej | 358 |
| REVIEV | N ARTICLES/PRACE POGLĄDOWE | |
| | Olga Ye. Kovalenko, Olha Ye. Yuryk, Olena V. Litvin, Liliana V. Klymenko Current Issues of the Implementation of Complementary Medical and Health-improving Methods in Medical Rehabilitation: on what are Attachment and Mistrust Based? Aktualne problemy wdrażania komplementarnych i poprawiających zdrowie metod w rehabilitacji medycznej: na czym opiera się przywiązanie i nieufność | 363 |
| | Olena O. Terzi, Igor V. Shpak Organizational and Legal Principles of Providing Medical Assistance for the Rehabilitation of Servicemen of the Armed Forces of Ukraine Organizacyjno-prawne zasady udzielania pomocy medycznej, w tym rehabilitacji, żołnierzom Sił Zbrojnych Ukrainy | 369 |
| | Natalia V. Kharchenko, Inna E. Shaparenko, Pavlo V. Khomenko Development of the Training of Rehabilitation Services Specialists in Ukraine Rozwój szkolenia specjalistów świadczących usługi rehabilitacyjne w Ukrainie | 373 |

Acta Balneologica

w prenumeracie www.actabalneologica.eu Prenumerata

Czasopismo
jest indeksowane w MEiN — 20 pkt.,
w bazie ESCI (Web of Science), EBSCO,
Index Copernicus
oraz w

Polskiej Bibliografii

Lekarskiej, Bibliografii Geografii Polskiej Cena rocznej prenumeraty Acta Balneologica (6 kolejnych wydań) – 60 zł dla członków Towarzystwa i studentów, 150 zł dla instytucji i osób niebędących członkami Towarzystwa. Odpowiednią kwotę należy wpłacać na konto:

Credit Agricole 82 1940 1076 3010 7407 0000 0000

Wydawnictwo Aluna ul. Przesmyckiego 29 05-510 Konstancin Jeziorna www.actabalneologica.eu

Zamówienie można również złożyć:

e-mailem: prenumerata@wydawnictwo-aluna.pl

listownie: Wydawnictwo Aluna ul. Przesmyckiego 29 05-510 Konstancin Jeziorna www.actabalneologica.eu

Application of "Polyana Kvasova" Mineral Water in the Complex Therapy of Patients with Gastro-esophageal Reflux Disease and Osteochondrosis of the Spine

Zastosowanie wody mineralnej "Polyana Kvasova" w kompleksowej terapii pacjentów z chorobą refluksową przełyku i osteochondrozą kręgosłupa

DOI: 10.36740/ABAL202204104

Yelyzaveta S. Sirchak, Yaroslav F. Filak, Vasilij Ye. Barani, Oleksandr I. Hetsko, Yaroslav O. Mykhalko, Nelli V. Bedey, Inna S. Borisova, Andriy V. Ilko

Uzhhorod National University, Uzhhorod, Ukraine

SUMMARY

Aim: To investigate the effectiveness of complex therapy using "Polyana Kvasova" mineral water in patients with GERD and osteochondrosis (OH) of the cervical and thoracic spine.

Materials and Methods: The examined patients included 56 *Helicobacter pylori* (HP)-positive patients with GERD and OH of the cervical and thoracic spine. The examined patients were divided into 2 groups depending on the scheme of complex treatment. All HP-positive patients with GERD and OH underwent standard triple anti-helicobacter therapy and itopride hydrochloride. Group I patients (n=26) received only the above-mentioned regimen. Patients of the II group (n=30) were additionally prescribed 100-150 ml of "Polyana Kvasova" carbonated bicarbonate-sodium mineral water (MW) as a natural antacid, warm, still 4 times a day (1.5 hours before meals and after 45 minutes after — both in the morning and evening) within 1 month.

Results: The complex therapy carried out had a positive effect on the endoscopic picture of GERD in patients with cervical and thoracic OH. The decrease in the severity of RE was accompanied by an increase in the number of GERD patients in whom the erosive form of reflux esophagitis was not detected during repeated fibroesophagogastroduodenoscopy (FEGDS) (mainly in the II group of examined patients -10.0% of patients, p<0.05). The additional prescription of "Polyana Kvasova" MW to the complex treatment increased the frequency of eradication of HP infection by 9.2% - p<0.05 at the background of more pronounced normalization of clinical and endoscopic signs of GERD.

Conclusions: 1. GERD is often manifested by atypical extraesophageal symptoms (up to 25.0-27.3% of cases) in patients with OH of the cervical and thoracic spine. 2. The use of standard triple AHT in combination with itopride hydrochloride is an effective method of correcting esophageal and extraesophageal clinical manifestations of GERD in patients with cervical and thoracic spine OH. 3. The additional prescription of "Polyana Kvasova" MW as part of the complex therapy of patients with GERD and OH of the cervical and thoracic regions is a safe, effective method for reducing clinical symptoms, the severity of esophageal lesions with repeated FEGD, and also contributes to increasing the frequency of HP infection eradication in the data patients.

Key words: gastroesophageal reflux disease, osteochondrosis, treatment, mineral water

Słowa kluczowe: choroba refluksowa przełyku, osteochondroza, leczenie, woda mineralna

Acta Balneol, TOM LXIV, Nr 4(170);2022:301-305

INTRODUCTION

Osteochondrosis (OH) of spine is also one of the most common diseases among the adult population, which affects from 40 to 80% of the world's inhabitants. Manifestations of OH are back pain, headaches, which are seen in 25-30% of patients after 30 years old [1, 2]. According to modern recommendations,

patients are prescribed non-steroidal anti-inflammatory drugs (NSAIDs) to reduce pain and improve the quality of life in case of the musculoskeletal system damage. Side effects of NSAIDs are very often observed during treatment with this group of drugs. The main negative property of all NSAIDs is a high risk of digestive tract disorders. Thus, dyspepsia is observed in 30-40%

of patients receiving NSAIDs, in 10-20% – erosions and ulcers of the stomach and duodenum, in 2-5% – bleeding and perforation. Dyspepsia is the main reason for discontinuation of NSAIDs in more than 50% of cases. Most often, this symptom is noted in patients with a history of digestive tract pathology [3].

Gastroesophageal reflux disease (GERD) is a polyetiological disease, the basis of which is the predominance of aggression factors over mucous membrane protection factors of the esophagus [4, 5]. Among the main factors in the development of GERD, obesity, pregnancy, stress, smoking, and diaphragmatic hernia are most often distinguished [6]. The nature of food (fatty, fried food, chocolate, coffee, alcohol, spices), medications (antibiotics, ascorbic acid, calcium channel blockers, antidepressants, and NSAIDs) also contribute to the development of GERD [7].

Nowadays proton pump inhibitors (PPIs) occupy a leading place in the treatment of acid-dependent diseases. At the same time, certain difficulties arise in the GERD patient's treatment [8]. The esophageal erosions healing time in many patients can reach 8-12 weeks, and some patients are refractory to taking antisecretory drugs [9]. Choosing treatment tactics for patients with combined pathology, when the appointment of drugs from the group of NSAIDs is inevitable, special attention should be paid to Helicobacter infection, the persistence of which can aggravate the clinical signs of GERD. Therefore, the search for alternative treatment schemes for patients with comorbid pathology is a particularly urgent issue for the modern medical community.

ΔIM

The aim of the study is to investigate the effectiveness of complex therapy using "Polyana Kvasova" mineral water in patients with GERD and OH of the cervical and thoracic spine.

MATERIALS AND METHODS

At the clinical base of the Department of Internal Diseases Propaedeutics of the Medical Faculty of the SHEI "UzhNU" (gastroenterological, endocrinological, neurological department of the KNP "ZOKL named after A. Novak" TRC and patients who were under outpatient observation by a family doctor at their residence place) during 2019-2022 years, 56 *Helicobacter pylori* (HP)-positive patients with GERD and OH of the cervical and thoracic spine were examined. Among the examined patients, there were 32 (57.1%) men, 24 (42.9%) women. The average age was 43.6±4.2 years. The control group included 20 practically healthy people (12 men (60.0%), 8 women (40.0%)). The average age was 44.1±5.2 years.

All studies were performed with the consent of the subjects, and the methodology of their conduct was in accordance with the Helsinki Declaration of Human Rights of 1975 and its revision of 1983, the Convention of the Council of Europe on Human Rights and Biomedicine, and the legislation of Ukraine.

All examined patients were subjected to anthropometric, general clinical, laboratory and instrumental methods of examination. OH of the cervical and thoracic spine was diagnosed based on physical, general clinical examination methods, as well as the results of computed tomography of the spine.

The diagnosis of GERD was established according to the criteria of the unified clinical protocol (order of the Ministry of Health of

Ukraine dated 31.10.2013 № 943) taking into account complaints, endoscopic examination data, etc. To confirm the diagnosis, the examined patients underwent fibroesophagogastroduodenoscopy (FEGDS) using endoscopy equipment Pentax ERM-3300 video processor and flexible fiber endoscopes Pentax E-2430, GIF-K20. Also, 24-hour pH monitoring according to Prof. V.N .Chernobrovy's method was performed.

The Los Angeles (LA) classification (1998) was used for endoscopic assessment of the degree of damage to the esophagus:

Grade A - single erosion ≤5 mm;

Grade B $- \ge 1$ erosion> 5 mm long that does not occupy the entire space between 2 adjacent folds of the esophagus;

Grade $C - \ge 1$ erosion that occupies the entire space between ≥ 2 folds of the esophagus and $\le 75\%$ of the perimeter of the esophagus;

Grade D - erosions or ulcers occupying \geq 75% of the esophageal perimeter [10].

In the examined patients, HP-infection was diagnosed using a rapid urease test (CLO-test) before the comprehensive treatment. The effectiveness of eradication therapy was assessed 4 weeks after treatment using the ¹³C-urea breath test (¹³C-UBT) (IZINTA, Hungary).

The examined patients with GERD and OH of the cervical and thoracic spine were divided into 2 groups depending on the scheme of complex treatment. All HP-positive patients with GERD and OH of the cervical and thoracic spine underwent standard triple anti-helicobacter therapy (AHT) for 14 days (Pantoprazole ("Ulsepan" by World Medicine) 40 mg twice a day + Amoxicillin 1000 mg twice a day + Clarithromycin 500 mg twice a day 30-40 minutes before meals) in combination with Saccharomyces boulardii ("Lotardi" by Ananta Medicare, India) 1 capsule (500 mg) twice a day. Treatment with pantoprazole was continued for up to 1 month at 40 mg once a day in the morning 40 minutes before meals. To normalize the work of the upper parts of the gastrointestinal tract, itopride hydrochloride ("Motoprid" of the firm "Kyyivskyy Vitaminnyy Zavod", Ukraine) was prescribed 50 mg 3 times a day before meals for 1 month. Group I patients (n=26) received only the above-mentioned regimen. Patients of the II group (n=30) were additionally prescribed 100-150 ml of "Polyana Kvasova" carbonated bicarbonate-sodium mineral water (MW) as a natural antacid, warm, still 4 times a day (1.5 hours before meals and after 45 minutes after - both in the morning and evening) within 1 month.

Changes in clinical symptoms were assessed in the dynamics, as well as at the end of the comprehensive treatment (after 4 weeks). The effectiveness of the performed AHT was determined 1 month after the complex treatment.

The analysis and processing of the results of the examination of patients was carried out using the Statistics for Windows v.10.0 computer program (StatSoft Inc, USA) using parametric and non-parametric methods of evaluating the obtained results.

RESULTS

The leading clinical manifestation of digestive system upper parts damage in examined patients with GERD and OH of

the cervical and thoracic spine before treatment was acid belching, heartburn and dysphagia, which are considered typical manifestations of reflux disease. After a detailed analysis, it was established that some of the examined patients with GERD and OH of the cervical and thoracic spine often complain of a sore throat, hoarseness, a lump in the throat, as well as a dry cough, the presence of chest pain along the esophagus, disturbances of the heart work, which occurs more often after the consumption of fatty, fried food, carbonated drinks and coffee, which we considered as extraesophageal manifestations of GERD. These complaints before treatment in the examined patients indicated a typical extraesophageal GERD manifestation in Table 1.

The prescription of AHT in combination with itopride hydrochloride in patients with cervical and thoracic spine OH had a positive effect on the GERD clinical picture. It should be noted a significant reduction in the manifestations of dysphagia, heartburn, as well as extraesophageal manifestations of reflux disease, such as a hoarseness, dry cough, interruptions in the work of the heart already at the end of the 2nd week of complex treatment in both groups of examined patients. At the same time, the more pronounced therapeutic effect of the performed complex treatment was in patients of the II group, who additionally received MW "Polyana Kvasova".

The diagnosis of GERD was confirmed in all patients with the help of FEGDS before the comprehensive treatment initiation.

During endoscopic examination, gastroesophageal reflux and reflux esophagitis (RE) of various degrees of severity were observed in all patients with cervical and thoracic OH (Table 2).

During endoscopic examination of patients with cervical and thoracic spine OH combined with GERD, the degree of RE severity before treatment often corresponded to LA-B and LA-C degrees. The endoscopic picture of the examined patients with combined pathology was characterized by generalized, persistent edema, hyperemia of the mucous membrane along with multiple hemorrhagic elements. It has also been established that duodenogastric reflux (DGR) and esophageal candidiasis are often found in patients with GERD in combination with OH.

The complex therapy carried out had a positive effect on the endoscopic picture of GERD in patients with cervical and thoracic OH. The decrease in the severity of RE was accompanied by an increase in the number of GERD patients in whom the erosive form of reflux esophagitis was not detected during repeated FEGDS (mainly in the II group of examined patients – 10.0% of patients, p<0.05). Complex therapy using MW "Polyana Kvasova" also led to a significant decrease in the number of patients with DGR (by 26.6%, respectively – p < 0.01).

The most objective method of evaluating the performed AHT is the frequency of HP infection eradication after a course of treatment in Figure 1.

Table 1. Dynamics of GERD clinical signs in examined patients with OH of the cervical and thoracic spine under the influence of complex therapy

| | | Examined patients with GERD and OH | | | | |
|--|------------------|------------------------------------|------------------|-----------------|--|--|
| | I group (n=26) | | II group (n=30) | | | |
| | before treatment | after treatment | before treatment | after treatment | | |
| Typical manifestation of GERD | 57,7 | 57,70% | | | | |
| - heartburn | 86,7 % | 26,7 %** | 88,9 % | 16,7 %**,+ | | |
| - belching sour | 66,7 % | 20,0 %** | 72,2 % | 16,7 %** | | |
| - dysphagia | 50,0 % | 13,3 %** | 55,6 % | 5,6 %**,+ | | |
| Atypical manifestation of GERD | 42,3 | 3 % | 40,0 % | | | |
| Dental | 27,3 | 27,3 % | | | | |
| - dental caries | 66,7 % | 33,3 %** | 66,7 % | 33,3 %** | | |
| - periodontal disease | 66,7 % | - | 66,7 % | - | | |
| - stomatitis | 100,0 % | 33,3 %** | 100,0 % | - | | |
| Otolaryngological | 36,3 % | | 33,3 % | | | |
| - tickling in the throat | 75,0 % | - | 100,0 % | 25,0 %** | | |
| - hoarseness | 75,0 % | 25,0 %** | 75,0 % | - | | |
| - a lump in the throat | 100,0 % | 50,0 %** | 75,0 % | - | | |
| - chronic cough | 50,0 % | 25,0 %* | 50,0 % | 25,0 %* | | |
| Cardiac | 18,2 % | | 16,7 % | | | |
| - retrosternal pain along the esophagus | 100,0 % | 50,0 %** | 100,0 % | - | | |
| - interruptions in the work of the heart | 100,0 % | - | 100,0 % | - | | |
| Bronchopulmonary | 18,7 | 18,2 % | | | | |
| - dry cough | 100,0 % | - | 100,0 % | | | |
| - night apnea attacks | 50,0 % | 50,0 % | 66,7 % | 33,3 %**,+ | | |

Note: the difference between indicators in patients before and after treatment is significant: *-p<0.05; **-p<0.01; the difference between indicators in patients of the I and II groups after treatment is significant: +-p<0.05

Table 2. Dynamics of endoscopic changes in examined patients with GERD and OH of the cervical and lumbar spine under the influence of complex therapy

| | Examined patients with GERD and OH | | | | | |
|---|------------------------------------|------------------------------------|------------------|------------------------------------|--|--|
| Endoscopic signs | I group (n=26) | | II group (n=30) | | | |
| | before treatment | after treatment (after 4 weeks) | before treatment | after treatment (after 4 weeks) | | |
| Reflux esophagitis (degree of severity according to the LA classification): | | | | | | |
| Absence of the esophagus damage | _ | _ | _ | 10,0 % | | |
| LA-A | 19,2 % | 50,0 %** | 16,7 % | 56,7 %** | | |
| LA-B | 50,0 % | 34,6 %* | 50,0 % | 23,3 %**,+ | | |
| LA-C | 30,8 % | 15,4 %* | 30,0 % | 10,0 %** | | |
| LA-D | - | - | 3,3 % | - | | |
| Candidal esophagitis | 26,1 % | 7,7 %** | 23,3 % | 6,7 %** | | |
| DGR | 42,3 % | 34,6 %* | 43,3 % | 16,7 %**,++ | | |

Note: the difference between indicators in patients before and after treatment is significant: * - p < 0.05; ** - p < 0.01; the difference between indicators in patients of the I and II groups after treatment is significant: + - p < 0.05: ++ - p < 0.05: ++ - p < 0.01

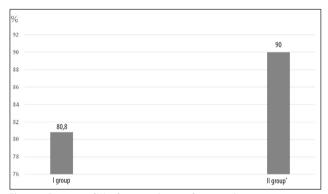

Figure 1. Frequency of HP infection eradication after comprehensive treatment Note: the difference between indicators in patients of the I and II groups after treatment is significant: *-p < 0.05

A high frequency of eradication of HP infection in patients with GERD and OH of the cervical and thoracic spine on the background of standard triple AHT in combination with Saccharomyces boulardii was established. However, the additional prescription of "Polyana Kvasova" MW to the complex treatment increased the frequency of eradication of HP infection by 9.2% – p<0.05 at the background of more pronounced normalization of clinical and endoscopic signs of GERD.

DISCUSSION

Patients who require long-term use of NSAIDs to reduce the severity of pain syndrome, including those with OH, represent a special contingent of patients with high comorbidity, including damage to the digestive organs, which requires a complex approach in terms of diagnosis and treatment. The prescription of AHT in combination with itopride hydrochloride to patients with GERD and OH of the cervical and thoracic spine is an effective method for rapid clinical symptoms severity reducing. At the same time, the inclusion of natural remedies that affects several pathogenetic links of comorbid pathology in the complex treatment, is an important element of the therapy of these patients, and is safe for long-term use.

"Polyana Kvasova" is carbonated (1681 mg/l), medium mineralization (10.6 g/l), sodium bicarbonate mineral water, with an increased content of boron (in the form of metaboric acid) (0.195 g/l) and biologically active doses of fluoride (0.002 g/l) [11-14]. It has a slightly alkaline pH of 6.8, a high buffering and neutralizing capacity (81 mmol/l and 105 mmol/l, respectively), the HCO₃ content – is 7076 mg/l. The buffer capacity of MW is several times higher than antacids of cavity action, which are widely used in clinical practice (Almagel, Gastrofarm, Vicalin) [14].

It is known that carbonated sodium bicarbonate MWs are natural antacids, which reduce the acidity of gastric juice. The expression of antacid properties of MW depends not so much on water mineralization as on the level of hydrocarbons. "Polyana Kvasova" neutralizes the increased stomach acidity, which is equivalent to the effect of a 1% baking soda solution in terms of the alkalinization depth, but the neutral environment in the stomach is maintained much longer than after taking a solution of baking soda. When neutralizing hydrochloric acid in the stomach cavity under the influence of MW, the direct irritating effect of the acid on mucous membrane of the stomach and duodenum is weakened and the pH rises to 3.5-5.0. Such shallow alkalinization of gastric contents is more physiological and has less effect on the functional connections of the stomach with other digestive organs. When acidity decreases, proteolysis caused by the action of pepsin is inhibited, the peptic effect of gastric juice on mucous membrane of the esophagus, stomach, pancreas, biliary system, and proximal duodenum is weakened or lost [11, 14].

The anti-helicobacter effect of "Polyana Kvasova" water has been proven due to the bactericidal effect of metaboric acid [13]. Due to its remarkable antacid and buffering properties, "Polyana Kvasova" MW is the most effective for diseases of the stomach with increased acidity, reflux esophagitis, accompanying changes in the form of cholestasis and pancreatic stasis, as well as for chronic pancreatitis, hepatosis, hepatitis, and diabetes.

The results of our research also indicate the high effectiveness of the additional prescription of "Polyana Kvasova" MW as part of the complex therapy of patients with GERD and OH of the cervical and thoracic spine. The obtained data indicate a more pronounced positive dynamics of both esophageal and extraesophageal manifestations of GERD in OH, which, accordingly, is accompanied by a more pronounced positive changes of the esophagus mucous membrane in case of repeated FEGDS. Attention is also drawn to the significant reduction in the DGR manifestations on the background of taking "Polyana Kvasova" MW, and it should also be noted the increase in the frequency of HP infection eradication by 9.2% in patients with combined pathology. Therefore, the complex therapy of patients with GERD and OH of the cervical and thoracic spine using MW "Polyana Kvasova" is both effective and safe method of treatment for patients with combined pathology.

CONCLUSIONS

- 1. GERD is often manifested by atypical extraesophageal symptoms (up to 25.0-27.3% of cases) in patients with OH of the cervical and thoracic spine.
- The use of standard triple AHT in combination with itopride hydrochloride is an effective method of correcting esophageal and extraesophageal clinical manifestations of GERD in patients with cervical and thoracic spine OH.
- 3. The additional prescription of "Polyana Kvasova" MW as part of the complex therapy of patients with GERD and OH of the cervical and thoracic regions is a safe, effective method for reducing clinical symptoms, the severity of esophageal lesions with repeated FEGDS, and also contributes to increasing the frequency of HP infection eradication in the data patients.

References

- Keenan OJ, Tumer PG, Yeates D, Goldacre MJ. Epidemiology of hospitalized osteochondritis dissecans in young people: incidence, geographical variation and trends over time in England from 2002 to 2010. Knee. 2014;21(2):497–500.
- Marchenko OK, Manzhulovskij VN, Deshovij YeG. Kompleksnaya fizicheskaya reabilitatsiya pri osteokhondroze grudnogo otdela pozvonochnika s narusheniyem osanki [Complex physical rehabilitation for osteochondrosis of the thoracic spine with impaired posture]. Sportivna meditsina — Sports medicine. 2013;2:123-126. (in Russian).
- 3. Babinets LS, Halabitska IM. Evaluation of pancreatotropic and joint efficiency of intracellular systemic enzyme in osteoarthritis. Fam Med. 2020;5(91):66-69. (in Ukrainian).
- 4. Kazakov TA. Gastroesophageal reflux disease in patients with ischemic heart disease. Bulletin Russian Milit Med Acad. 2014;2 (46):101. (in Russian).
- 5. Singhal V, Khaitan L. Gastroesophageal reflux disease: diagnosis and patient selection. Ind J Sur. 2014;76(6):453-460.
- Viana A, Viana B, Pereira L, Viana E. Association Between Obesity and Gastroesophageal Reflux Disease in SUS Patients in the State of Bahia. Amer J Gastroent. 2017;112:S185-S186.
- 7. Perry KA, Pham TH, Spechler SJ et al. 2014 SSAT state-of-the-art conference: advances in diagnosis and management of gastroesophageal reflux disease. J Gastroint Surg. 12014;9(3):458-466.

- 8. Nasonov EL. The 2016 EULAT guidelines for the diagnosis and treatment of early arthritis. Sci Pract Rheumatol. 2017;55 (2):138-150 (in Russian).
- WHO (2011). World Health Organization, Global Recommendations on Physical Activity for Health. http://whqlibdoc.who.int/ publications/2010/9789241599979_eng.pdf. [date access 26.05.2022]
- Lundell LR, Dent J, Bennett JR et al. Endoscopic assessment of oesophagitis: clinical and functional correlates and further validation of the Los Angeles classification. Gut/2013;45(2):172-180.
- 11. Zavadjak MI, Gergelj VI. Born of volcanoes "Polyana Kvasova". Uzhhorod.: V.Padiaka. 1996:190.
- 12. Zavadjak MI, Marusanich BM, Nemes II. Polyana resort is an oasis of health. Uzhhorod.: V. Padjaka. 2004:122.
- Kirtich L, Gajsak M, Fekijshgazi B et al. The best mineral waters of Transcarpathia. Uzhhorod. Lira. 2002:79.
- Loboda MV, Kirtich LP. Mineral waters of Transcarpathia. Potable medical use. Uzhhorod.: "IVA". 1997:174.

The study was performed within the framework of the scientific topics "Polymorbid Pathology of Digestive System Diseases, Features of Pathogenesis and the Possibility of Correction" (state registration number 0118U004365) researched by the Department of Propedeutics of Internal Diseases of State University "Uzhhorod National University" and "Clinical and Pathogenetic Features of Polymorbid Diseases in the Digestive System and Development of Differentiated Therapy Scheme in the Conditions of the COVID-19 Pandemic" (state registration number 0121U110177).

Conflict of interest:

The Authors declare no conflict of interest

Received: 15.02.2022 **Accepted:** 16.07.2022

ADDRESS FOR CORRESPONDENCE:

Yelyzaveta S. Sirchak

Uzhhorod National University 1 Narodna sqr., 88000 Uzhhorod, Ukraine phone: +380509761794

e-mail: sirchakliza777@gmail.com

ORCID ID and AUTHORS CONTRIBUTION

0000-0003-0897-593X - Andriy V. Ilko (B)

0000-0001-6738-0843 — Yelyzaveta S. Sirchak (A, F) 0000-0002-7510-263X — Yaroslav F. Filak (B, D, E) 0000-0002-2616-2230 — Vasilij Ye. Barani (B) 0000-0003-1607-2714 — Oleksandr I. Hetsko (C) 0000-0002-9890-6665 — Yaroslav O. Mykhalko (E) 0000-0002-8885-025 8 — Nelli V. Bedey (C) 0000-0003-4254-6004 — Inna S. Borisova (E)

A - Research concept and design, B - Collection and/or assembly of data,C - Data analysis and interpretation, D - Writing the article, E - Critical review of the article, F - Final approval of article



Article published on-line and available in open access are published under Creative Common Attribution-Non Commercial-No Derivatives 4.0 International (CC BY-NC-ND 4.0)